



PRODEJ HŘEBCŮ

Pro Zemský hřebčinec Tlumačov s.p.o.



Rentgenová dokumentace hřebec CAVALIER

Rentgenová dokumentace hřebec CAVALIER <https://www.verejnedrazby.cz/A2863>









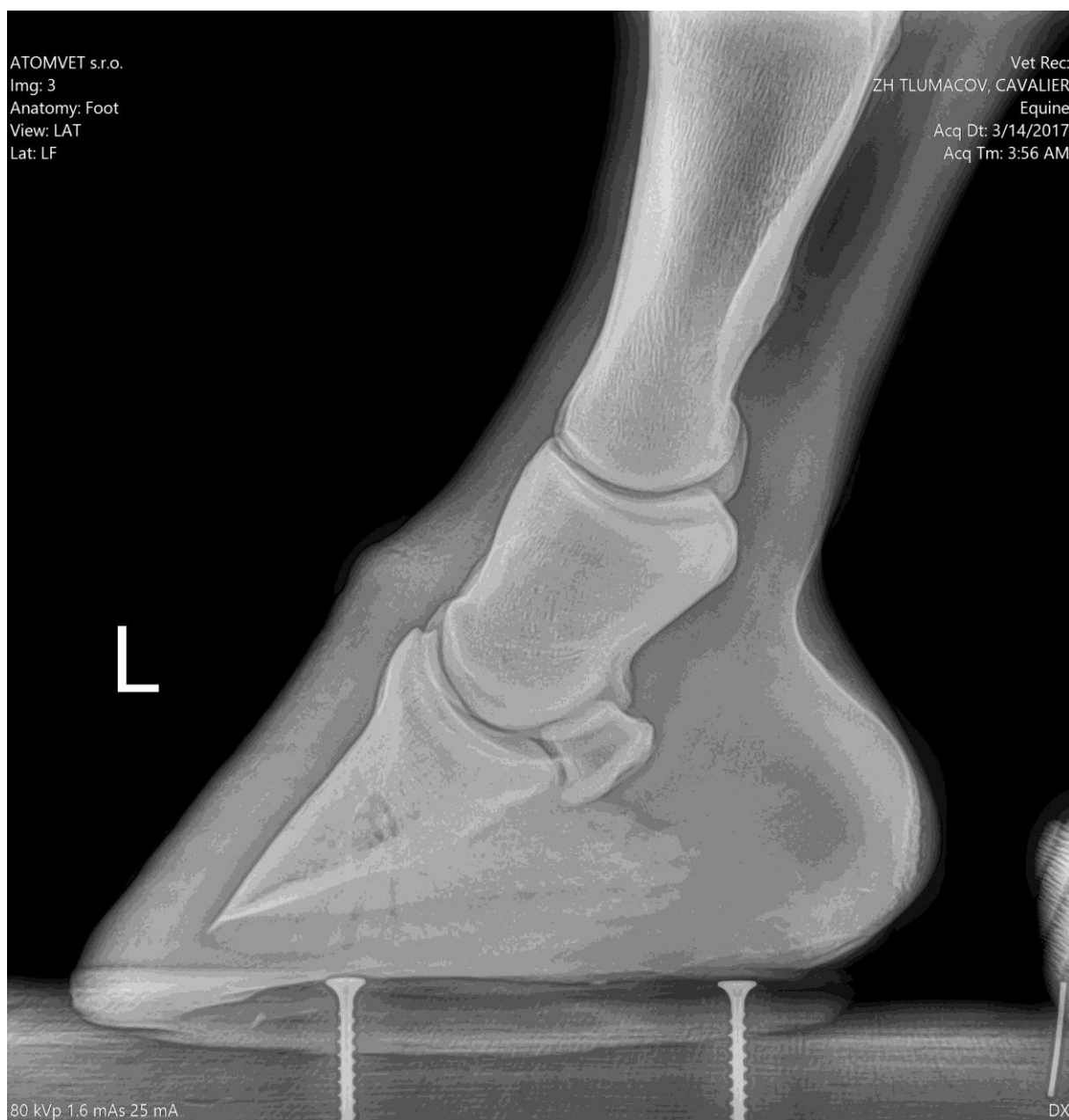

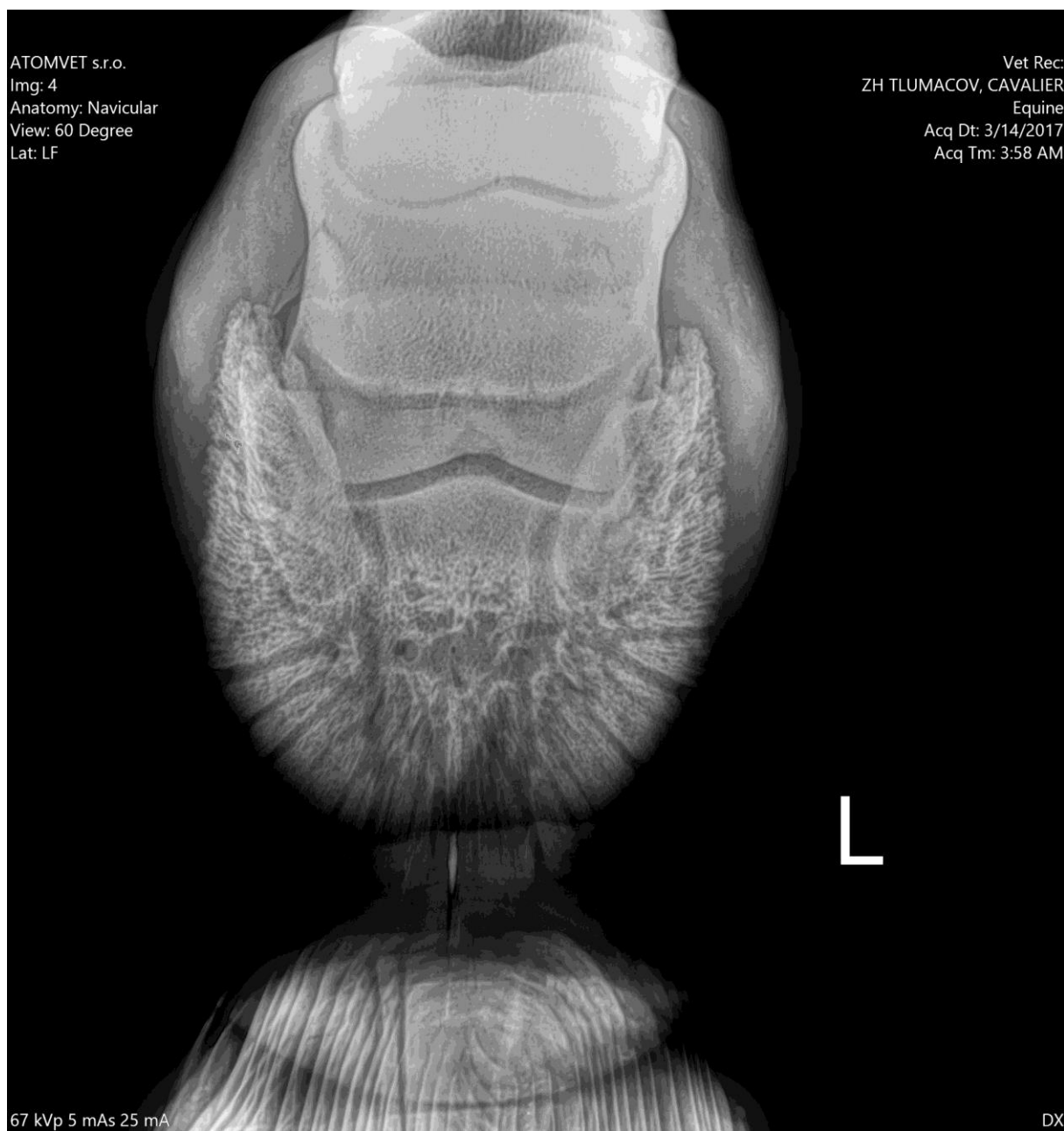

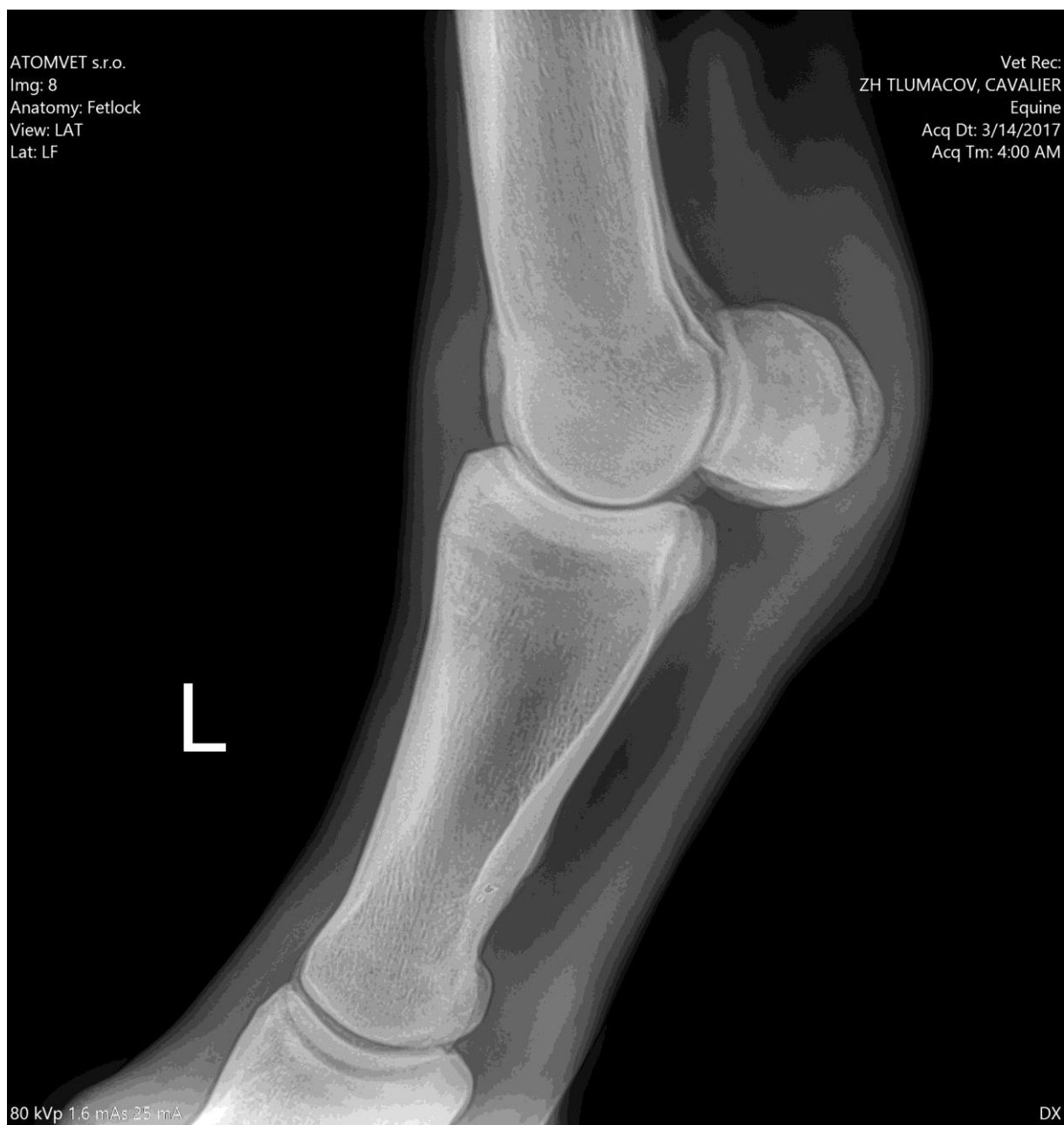

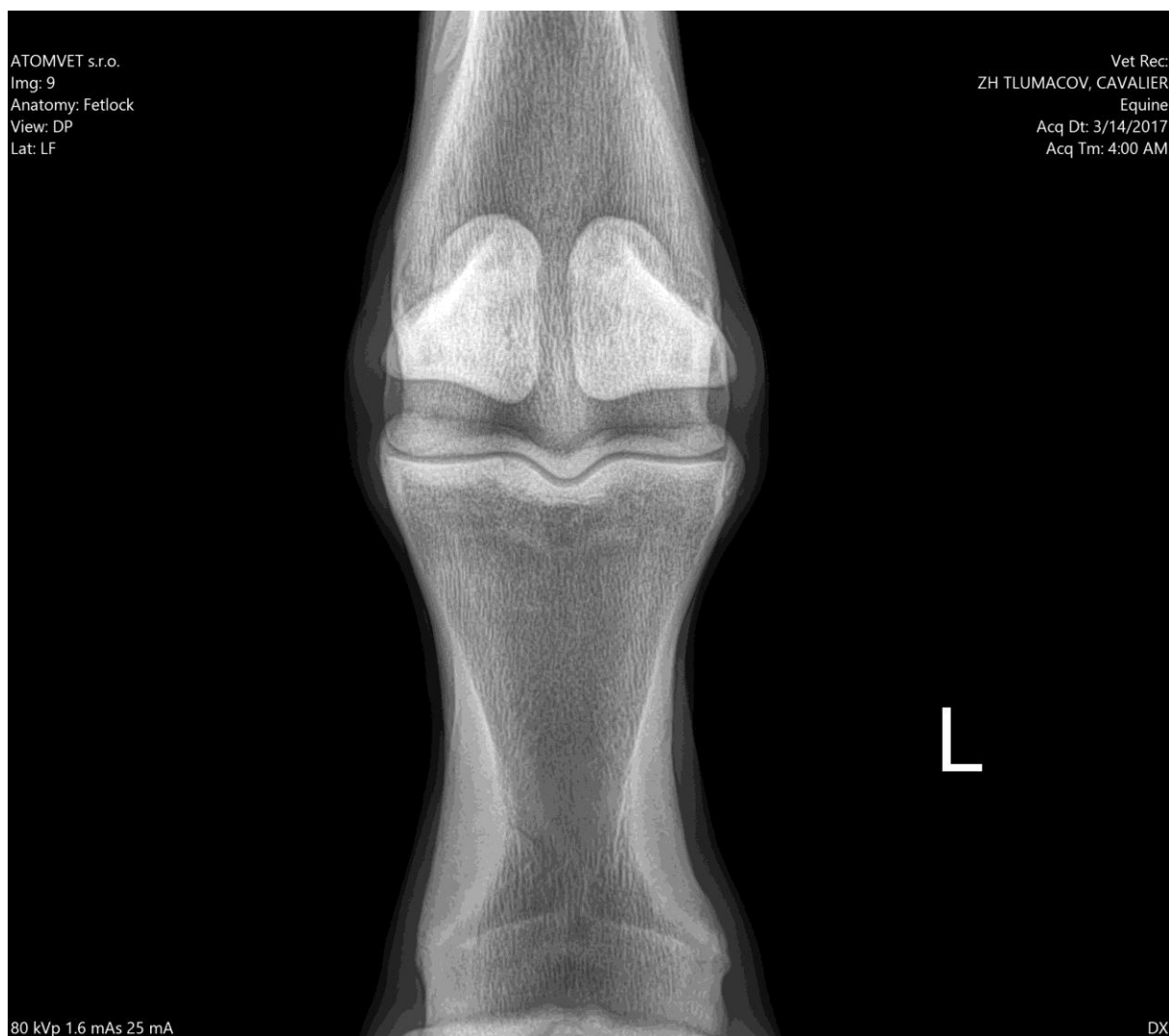

ATOMVET s.r.o.
Img: 10
Anatomy: Carpus
View: DLPMO
Lat: LF

Vet Rec:
ZH TLUMACOV, CAVALIER
Equine
Acq Dt: 3/14/2017
Acq Tm: 4:01 AM



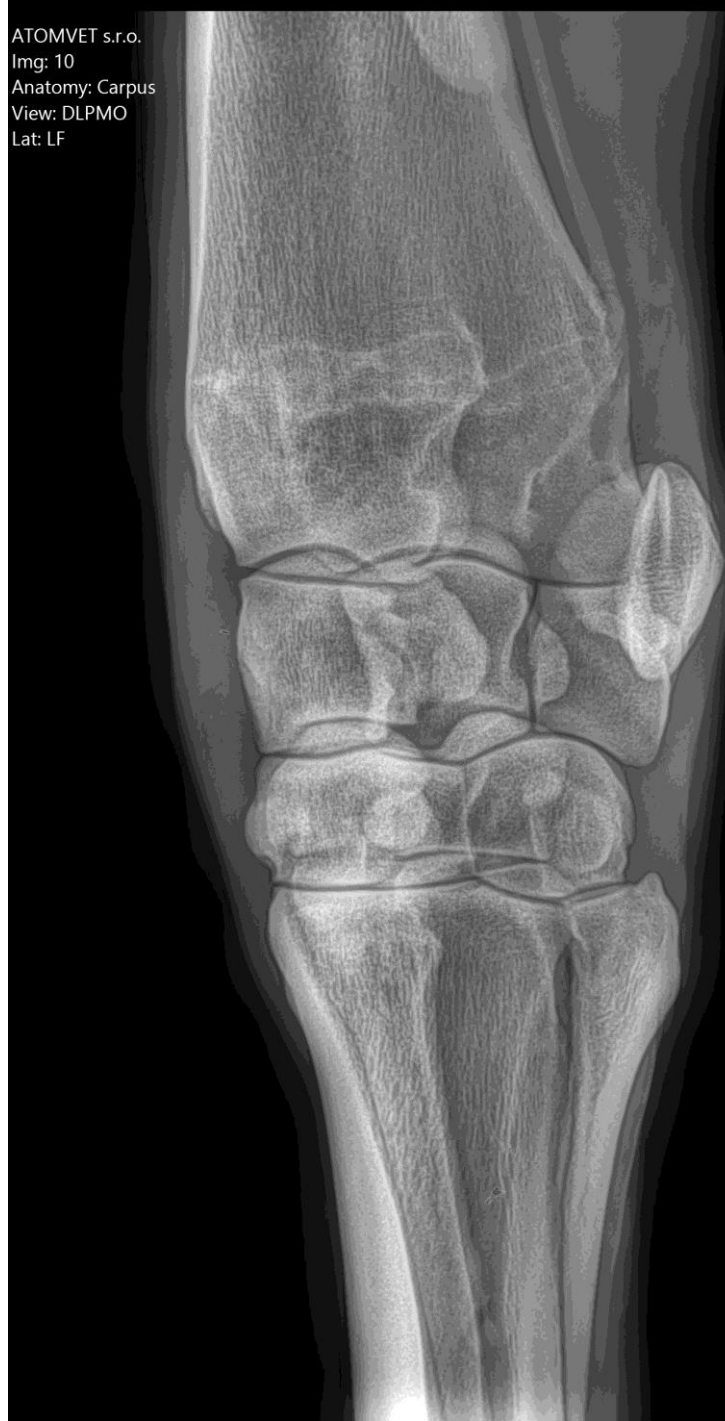

L

80 kVp 2.2 mAs 25 mA

DX



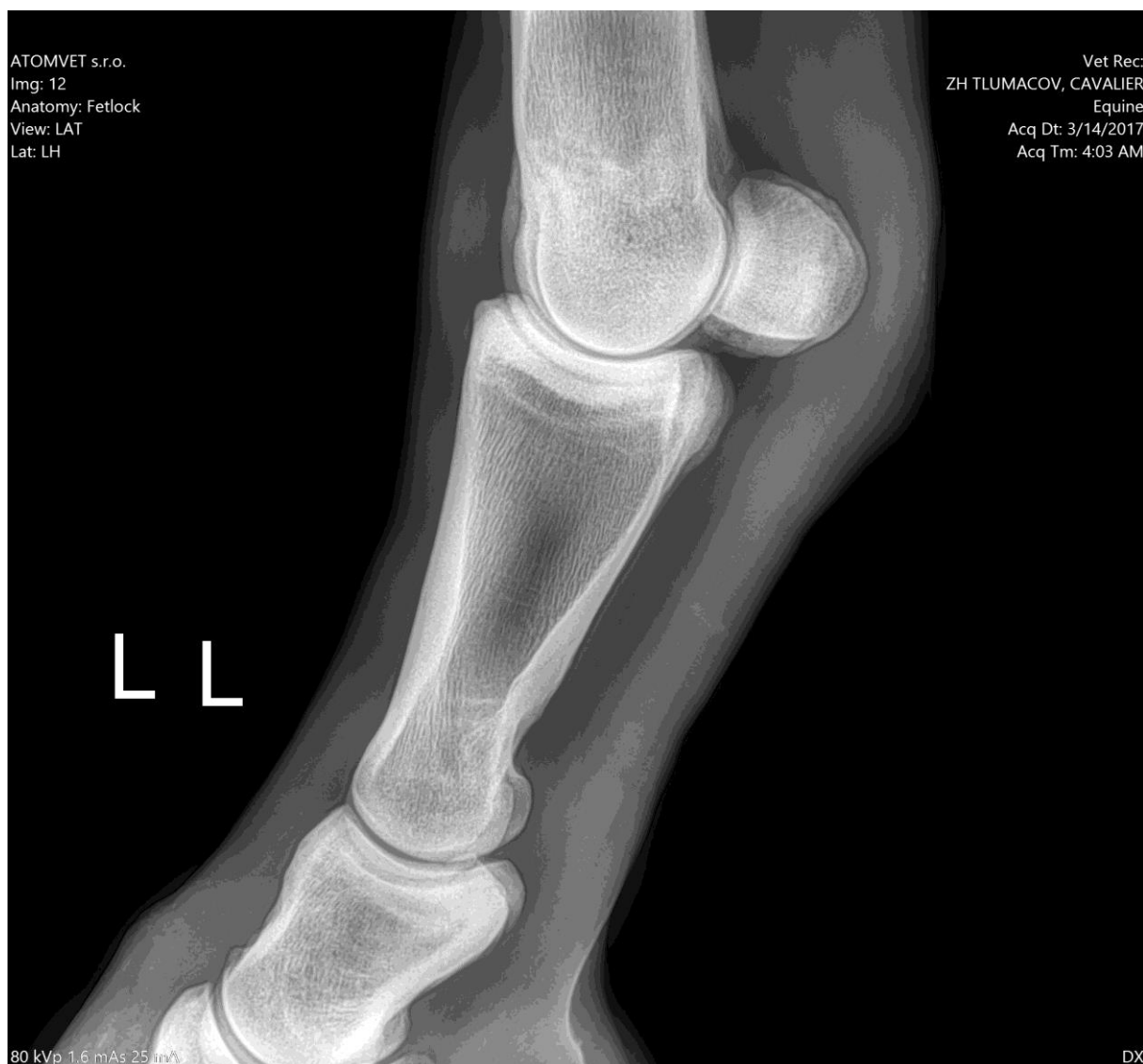

ATOMVET s.r.o.
Img: 13
Anatomy: Tarsus
View: LAT
Lat: LH

Vet Rec:
ZH TLUMACOV, CAVALIER
Equine
Acq Dt: 3/14/2017
Acq Tm: 4:04 AM





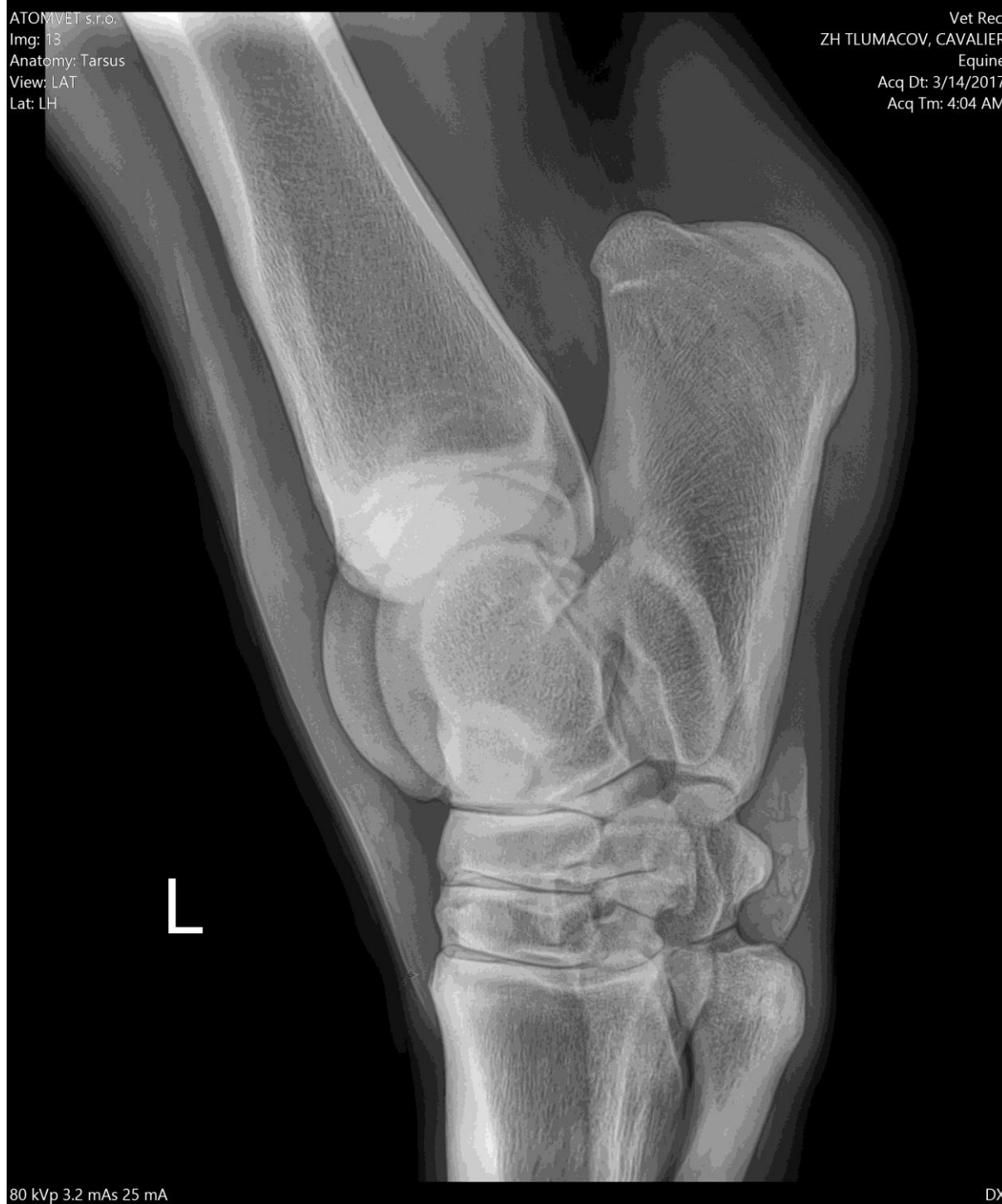

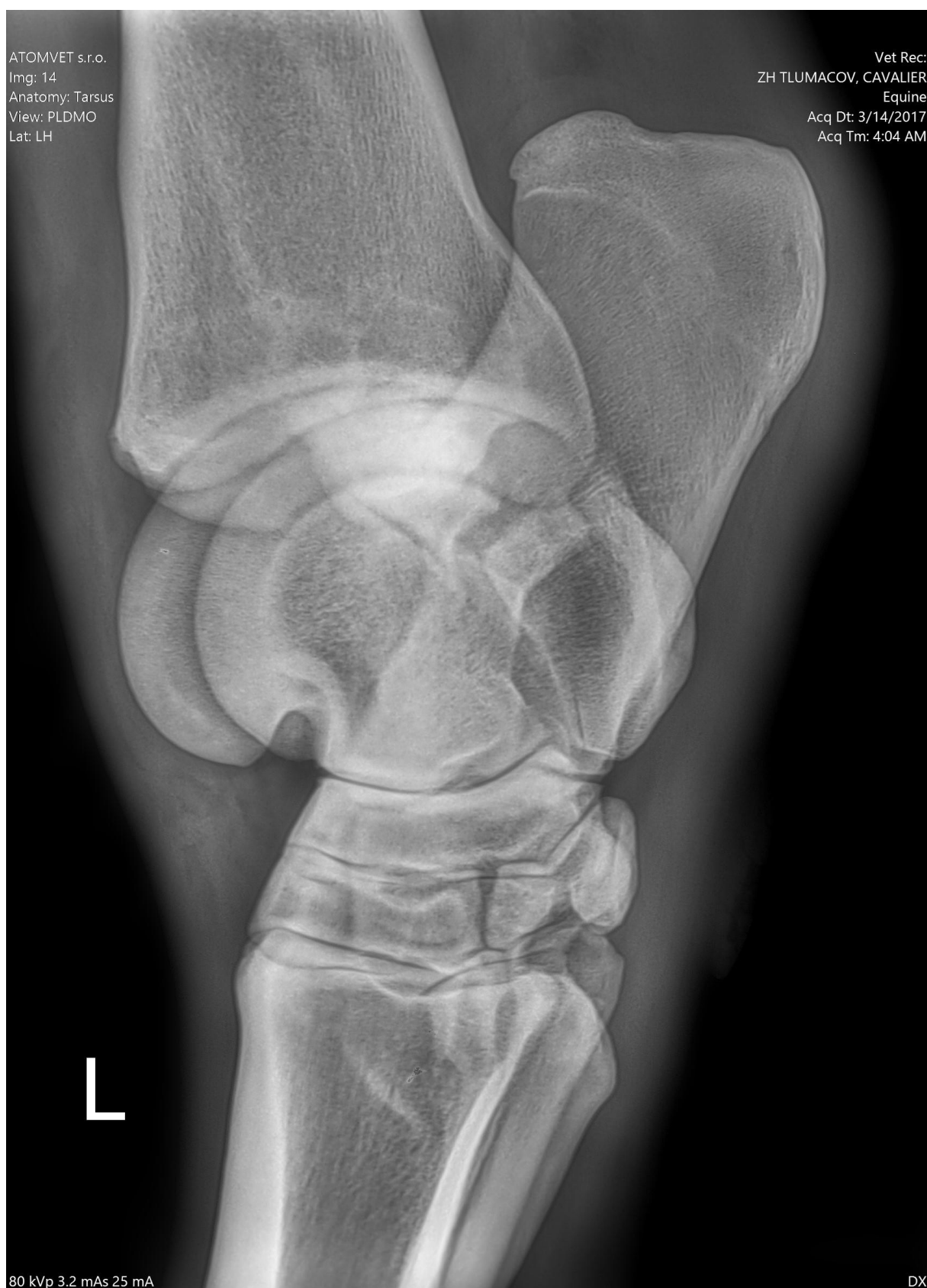

ATOMVET s.r.o.
Img: 15
Anatomy: Tarsus
View: DLPMO
Lat: LH

Vet Rec:
ZH TLUMACOV, CAVALIER
Equine
Acq Dt: 3/14/2017
Acq Tm: 4:05 AM



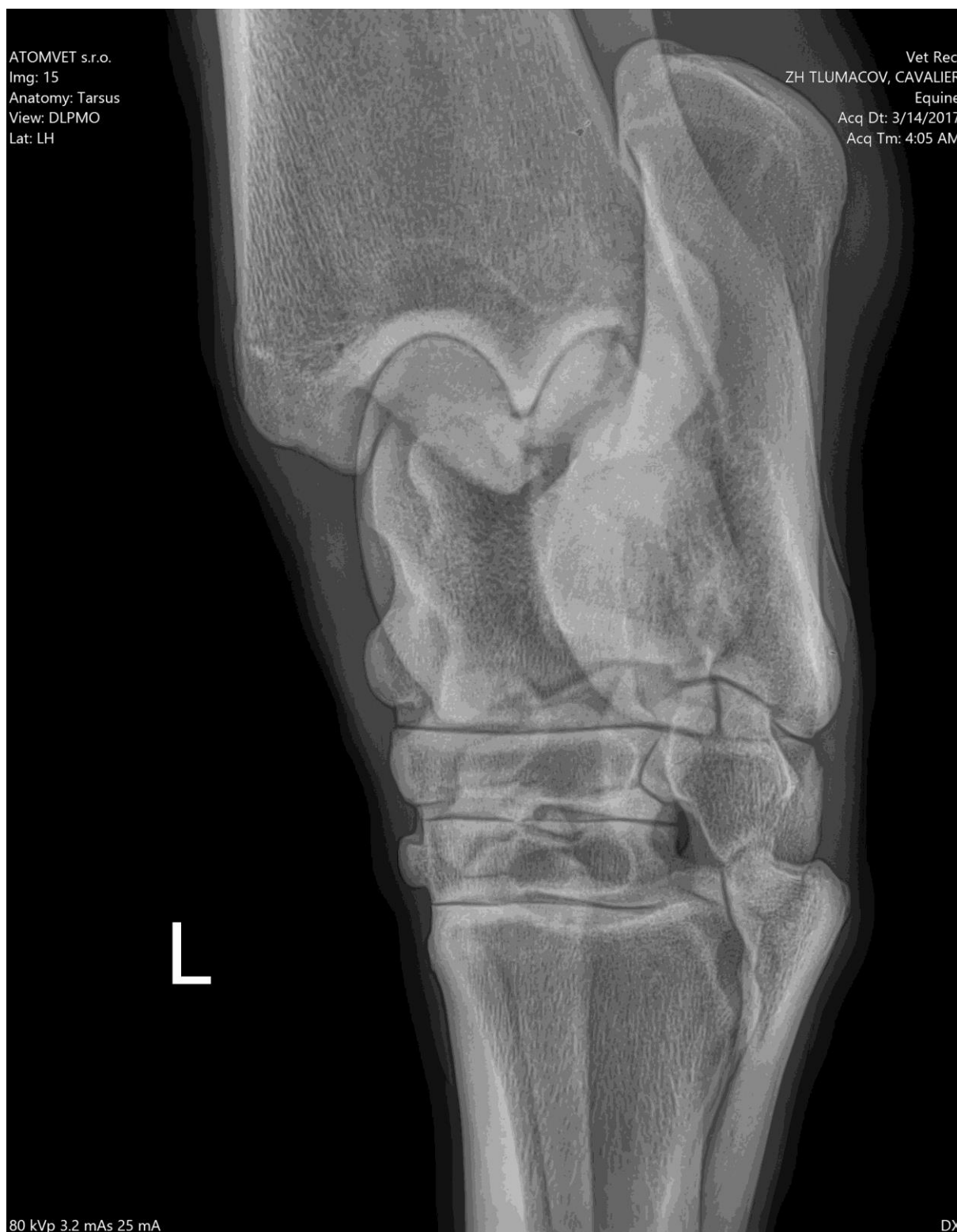

ATOMVET s.r.o.
Img: 18
Anatomy: Stifle
View: LAT
Lat: LH

Vet Rec:
ZHITUMACOV, CAVALIER
Equine
Acq Dt: 3/14/2017
Acq Tm: 4:06 AM





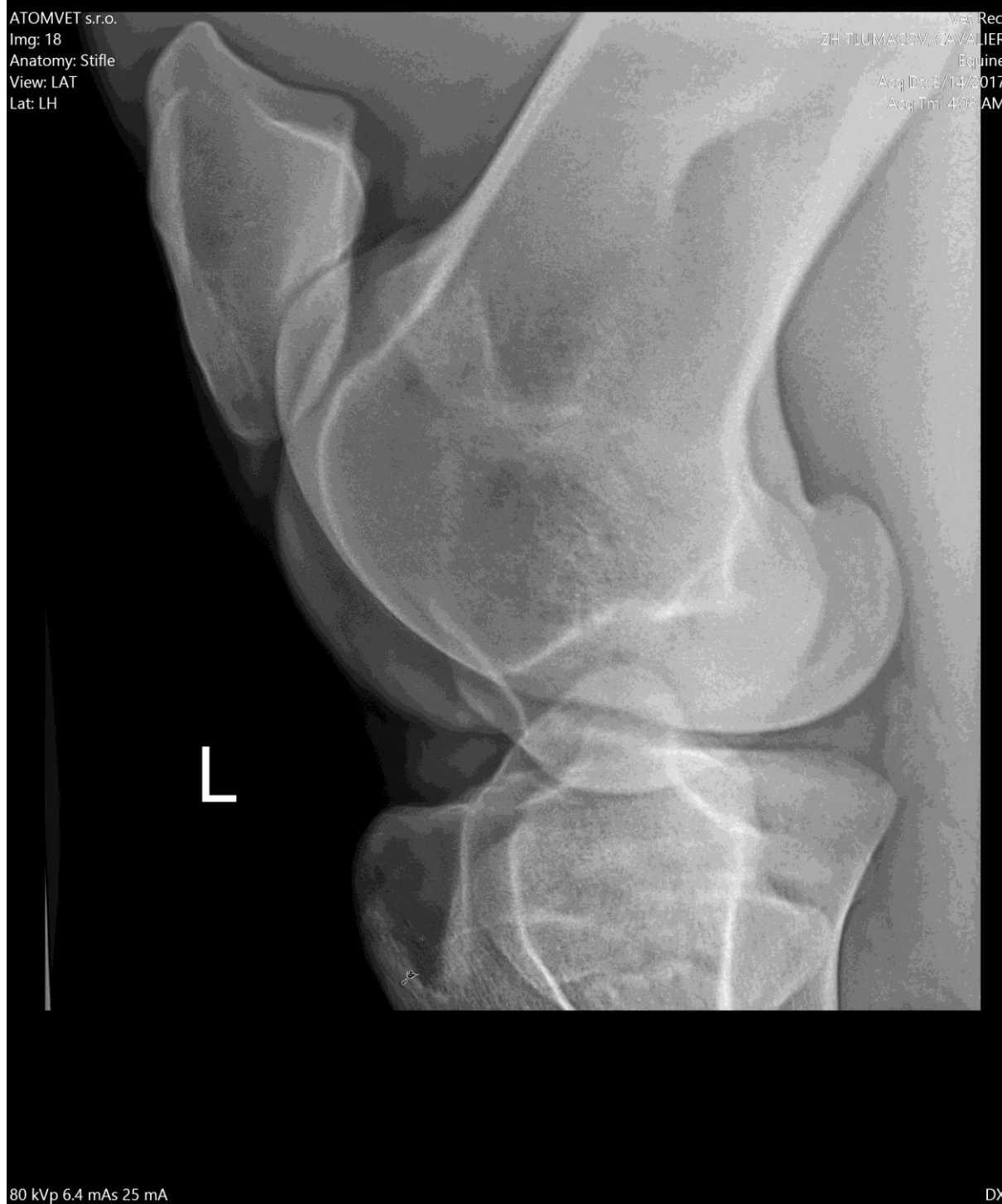

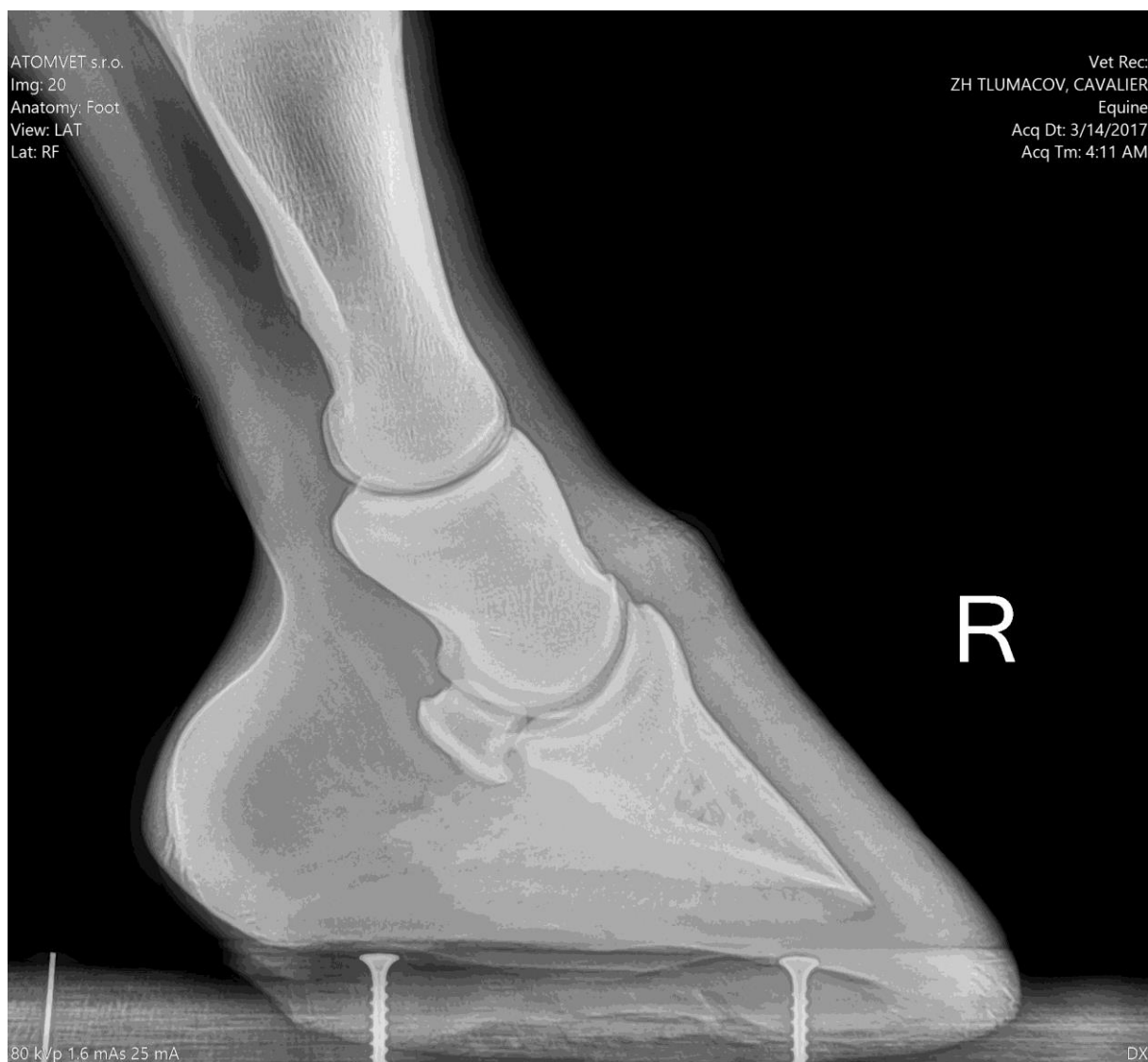

ATOMVET s.r.o.
Img: 21
Anatomy: Navicular
View: 60 Degree
Lat: RF

Vet Rec:
ZH TLUMACOV, CAVALIER
Equine
Acq Dt: 3/14/2017
Acq Tm: 4:13 AM

R

67 kVp 5 mAs 25 mA

DX

ATOMVET s.r.o.
Img: 23
Anatomy: Fetlock
View: LAT
Lat: RF

Vet Rec:
ZH TLUMACOV, CAVALIER
Equine
Acq Dt: 3/14/2017
Acq Tm: 4:15 AM



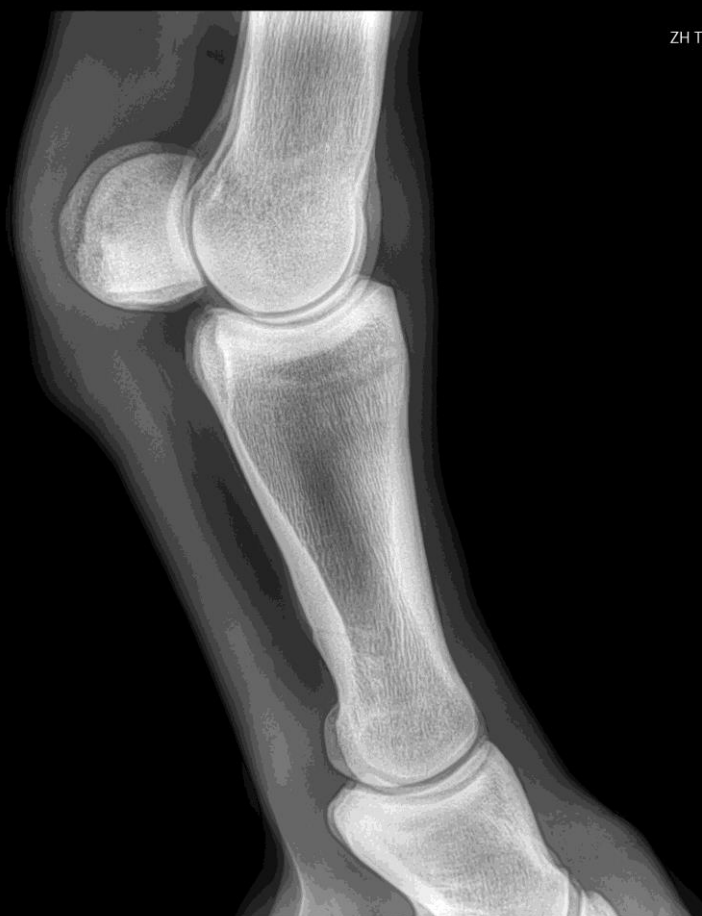

R

80 kVp 1.6 mAs 25 mA

DX

ATOMVET s.r.o.
Img: 24
Anatomy: Fetlock
View: DP
Lat: RF

Vet Rec:
ZH TLUMACOV, CAVALIER
Equine
Acq Dt: 3/14/2017
Acq Tm: 4:15 AM

R

80 kVp 1.6 mAs 25 mA

DX

ATOMVET s.r.o.
Img: 25
Anatomy: Carpus
View: DLPMO
Lat: RF

Vet Rec:
ZH TLUMACOV, CAVALIER
Equine
Acq Dt: 3/14/2017
Acq Tm: 4:15 AM





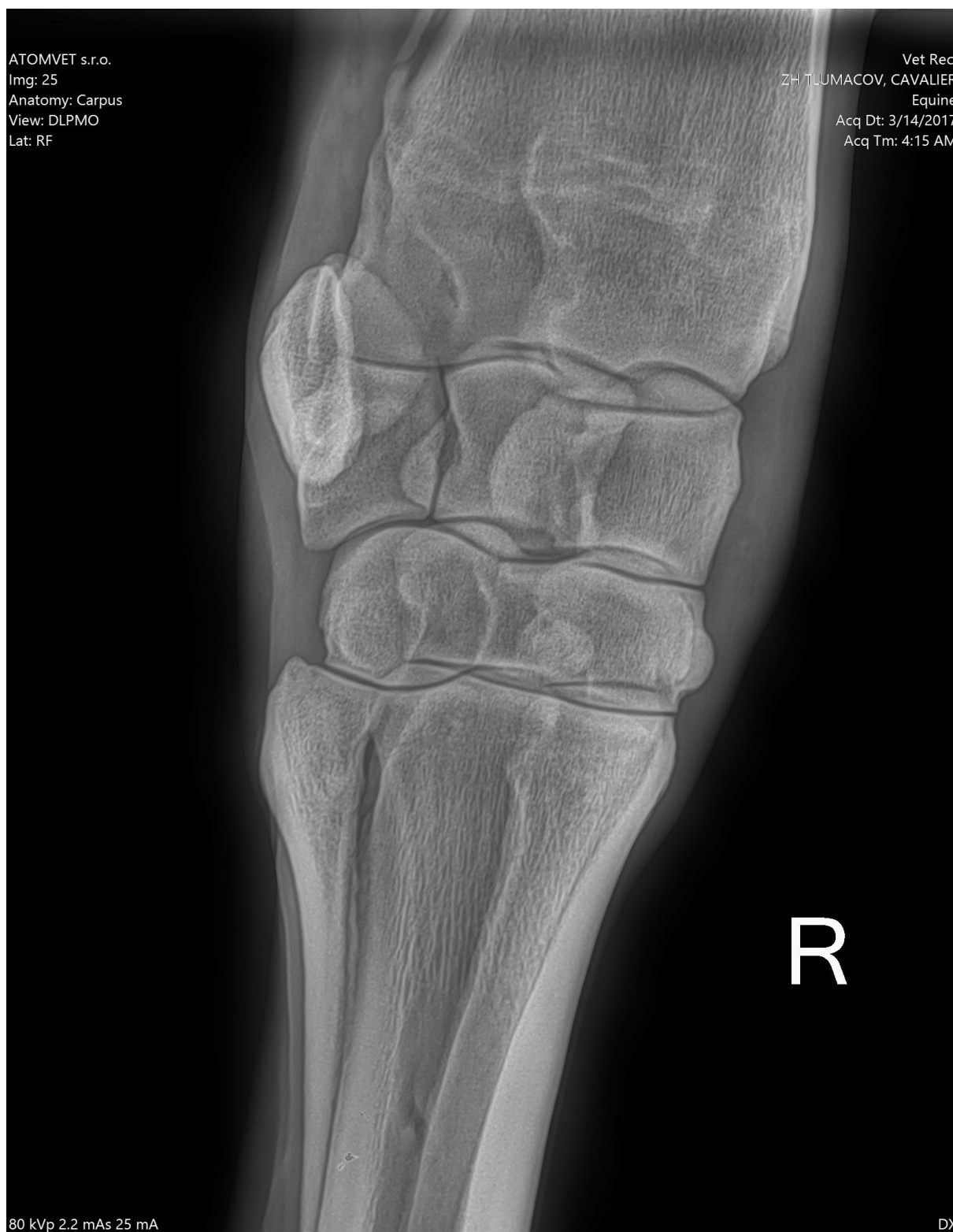

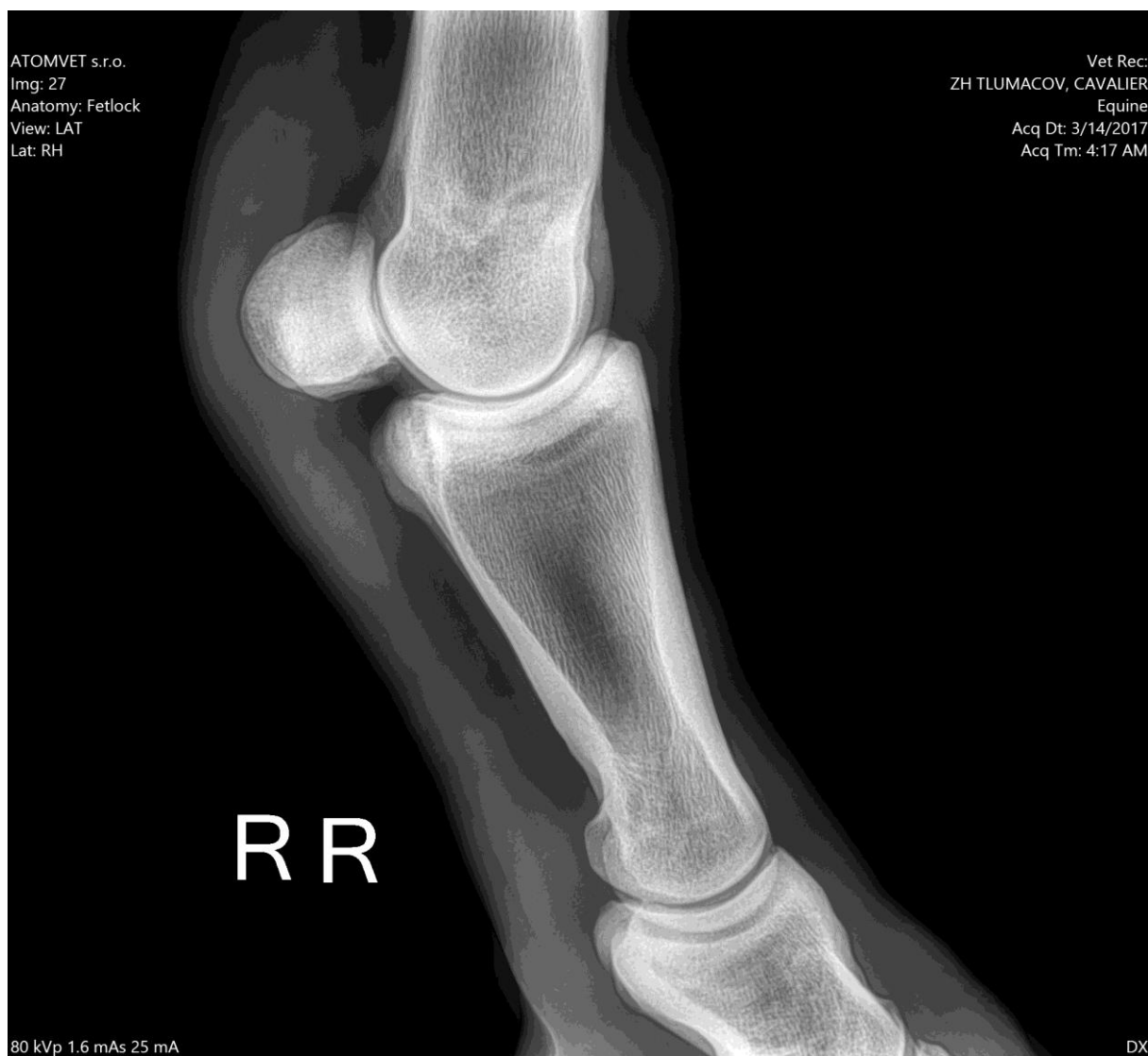

ATOMVET s.r.o.
Img: 29
Anatomy: Tarsus
View: LAT
Lat: RH

Vet Rec:
ZH TLUMACOV, CAVALIER
Equine
Acq Dt: 3/14/2017
Acq Tm: 4:18 AM



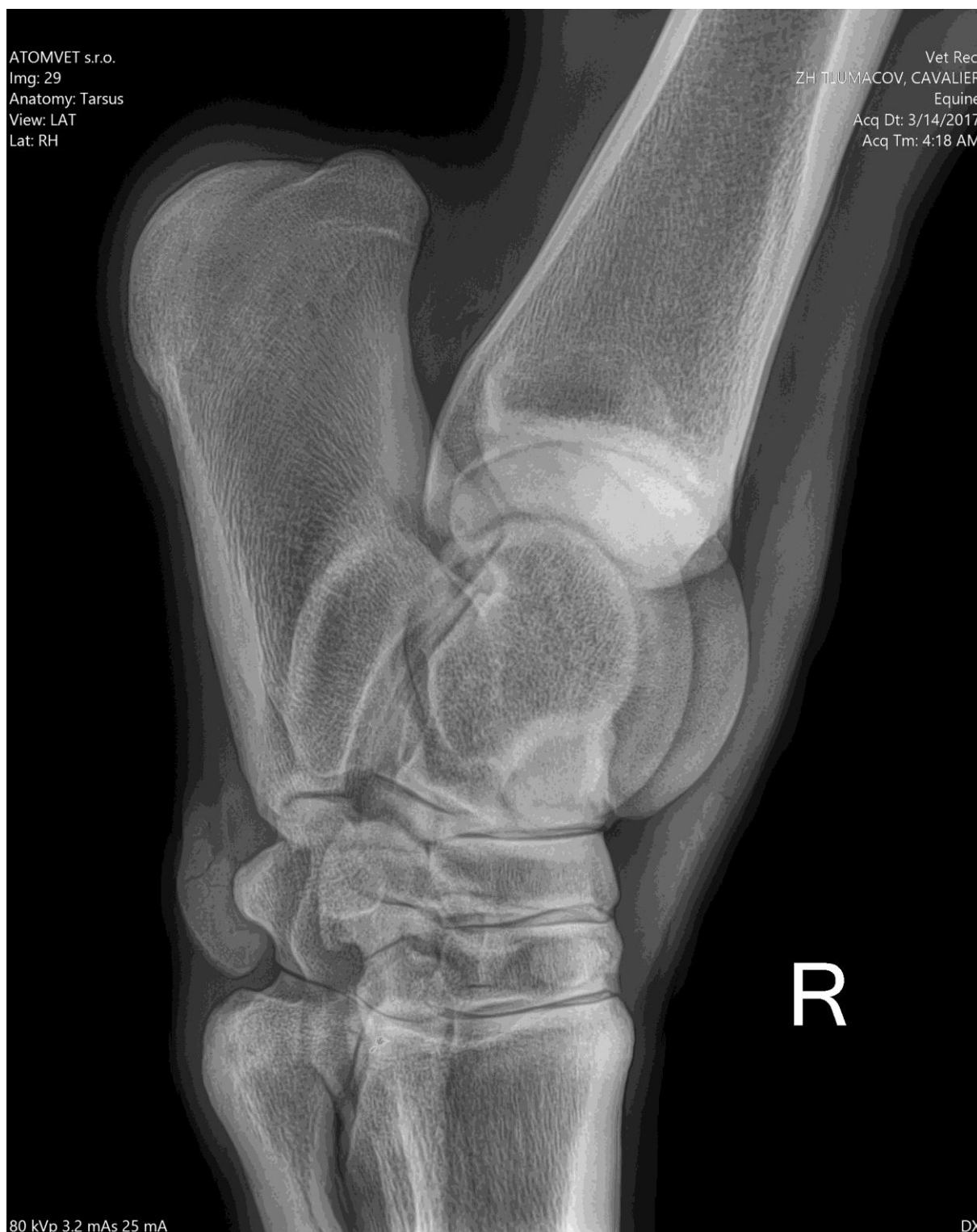

ATOMVET s.r.o.
Img: 30
Anatomy: Tarsus
View: DLPMO
Lat: RH

Vet Rec:
ZH TLUMACOV, CAVALIER
Equine
Acq Dt: 3/14/2017
Acq Tm: 4:18 AM



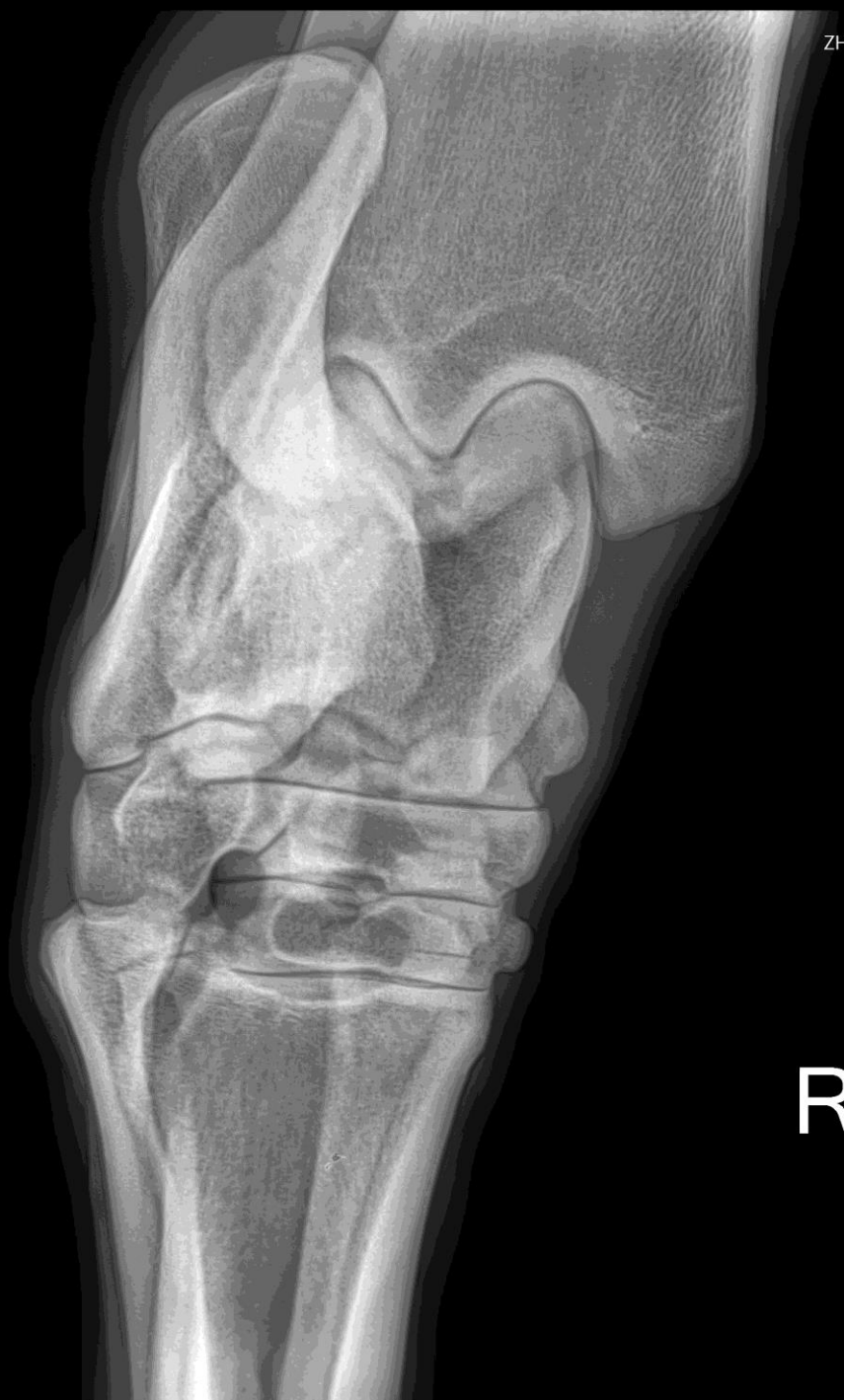

80 kVp 3.2 mAs 25 mA

DX

ATOMVET s.r.o.
Img: 31
Anatomy: Tarsus
View: PLDMO
Lat: RH

Vet Rec:
ZH TLUMACOV, CAVALIER
Equine
Acq Dt: 3/14/2017
Acq Tm: 4:20 AM



